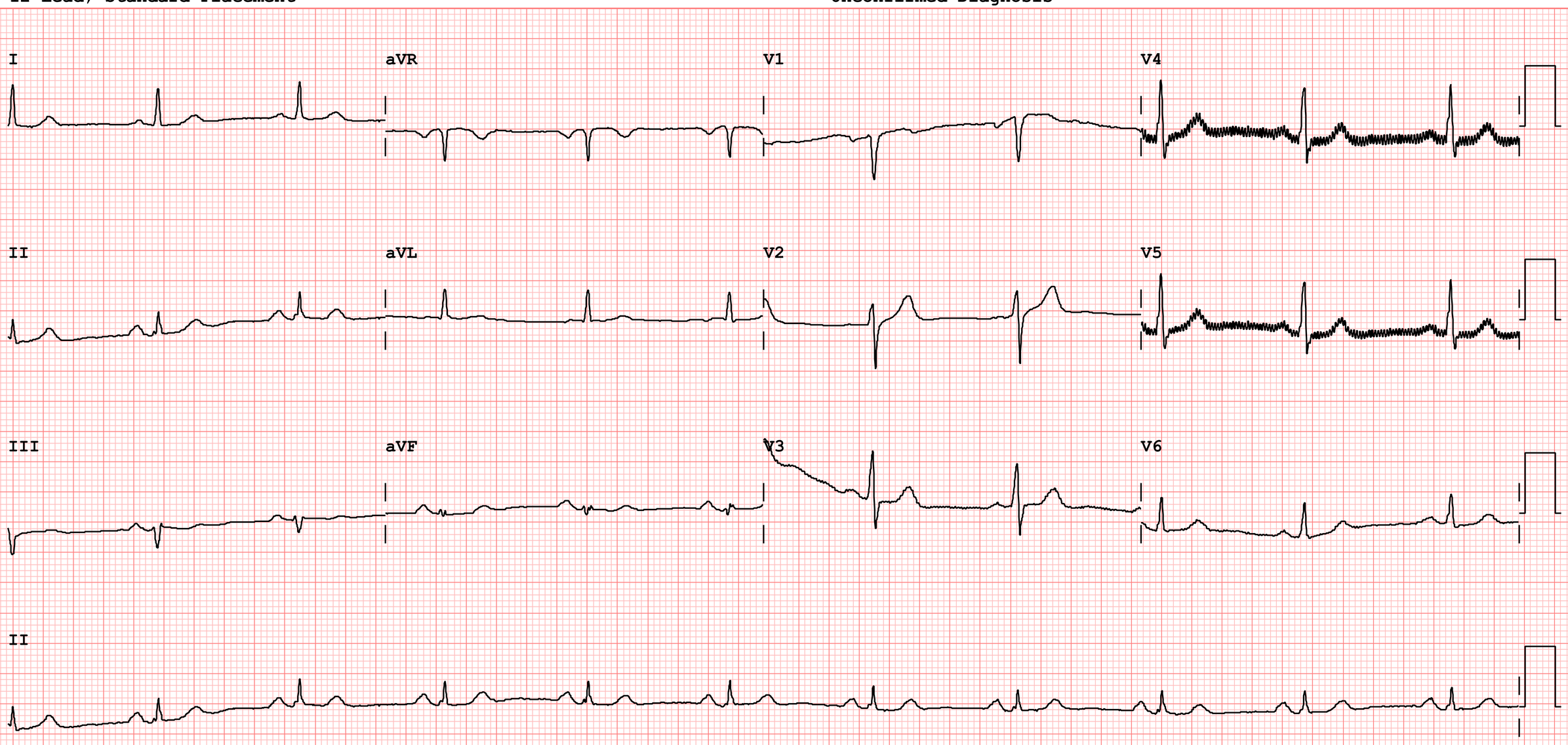
AVIRNENI SUDHAKARRAO 24/11/2022 13:59:52

62 Years Male SRINIVASA HEART CENTRE,HNK,WGL.

Rate	65	. SINUS RHYTHM.....normal P axis, V-rate 50- 99
RR	923	. CONSIDER RIGHT ATRIAL ENLARGEMENT.....P >0.24mV limb lead
PR	157	. BORDERLINE LOW VOLTAGE, EXTREMITY LEADS.....all extremity leads <0.6mV
QRSD	85	. REPOL ABNRM, PROB ISCHEMIA, ANTEROLATERAL LDS.....ST dep, T neg, I aVL V2-V6
QT	365	. BASELINE WANDER IN LEAD(S) I,III,aVL,V1,V3,V4,V5,V6
QTcB	380	
QTcF	375	
--AXIS--		
P	64	
QRS	8	
T	27	

- ABNORMAL ECG -

12 Lead; Standard Placement Unconfirmed Diagnosis



Device: Speed: 25 mm/sec Limb: 10 mm/mV Chest: 10.0 mm/mV F 60~ 0.15-150 Hz 100B CL P?